Animal Name: Annie Client: McLelland

| Date | Treatment and Progress | | Charge | Amount |
|---|---|---|---|---|
| 5-17-24 | D/d to iso anesthesia | | | |
| | 1cc oxytocin / 0.6cc cerenia / 0.7cc Rimadyl | | | |
| | uterus closed in 2 layers - simple cont.; inverting - 2-0 vicryl | | | |
| | 3 layer closure: abd. wall - 0-PDS - simple cont. | | | |
| | SQ simple interrupted, intradermal - 2-0 vicryl | | | |
| | 1 cc oxytocin | | | |
| | Rx: Vetprofen 75mg - ½ tab SID w/food start tom | | (4) | → |
| | Rx: Amoxicillin 250mg - 1 BID w/ food | | (14) | → |
| | | | | |
| | | | | |
| 5.20.24 | Lots of Panting | | | |
| | BAR on exam | | | |
| | heart/lungs WNL | | | |
| | mm pink/moist | | | |
| | CBC | | → | |
| | non-regen. anemia, WBC normal | | | |
| | OK for now, rev PRN | | | |
| | | | | |
| 7.10.24 | 2 Puppies - DHPP #1 & Fecal only | | | |
| 7½ weeks | | | | |
| 5th 4oz ♂ | Baskin - 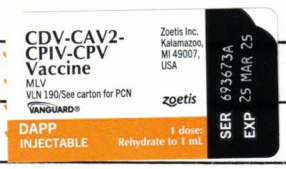  | | Healthy | → |
| 4th 9oz ♀ | red Robin 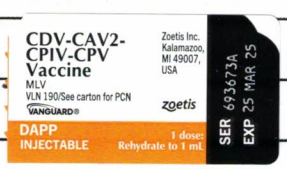  | | Healthy | → |
| | ~~collective fecal~~ | | | |
| | | | | |
| | | | | |

Animal Name: Annie Client: McLelland

| Date | Treatment and Progress | | Charge | Amount |
|---|---|---|---|---|
| 3-16-24 | Prog Test \|\| 7.2 | | | |
| | breed - AI to Robert - bce fresh excellent quality | | | |
| | repeat breeding Monday | | | |
| 3-18-24 | breed - Fresh AI to Robert bce | | | |
| 5-13-24 | Radiograp for Puppies 2+ puppies - 1 plan C-section Thurs. √progesterone | | 1st | |
| 5-16-24 | Progesterone test \|\| 3.1 → 99% chance of whelping in next 48 hrs. OK for C-Section today Owner decided to do tomorrow | | | |
| | IV cath | | | |
| | IV LRS | | | |
| | Sevo via mask → Sevo / Iso | | | |
| | ~~Amp SQ~~ | | | |
| | ~~Amp SQ~~ | | | |
| | C-Section. | | | |
| 5-17-24 | Exam \|\| Progesterone 0.6ng/mL | | | |
| | IV cath placed IV Fluids | | | |
| | C-section - sevodnesthesia | | | |
| | midline incision - uterus exteriorized | | | |
| | incision made into dorsal aspect of uterus @ bifurcation | | | |
| | 2 puppies delivered - 1 boy / 1 girl, both healthy | | | |